1



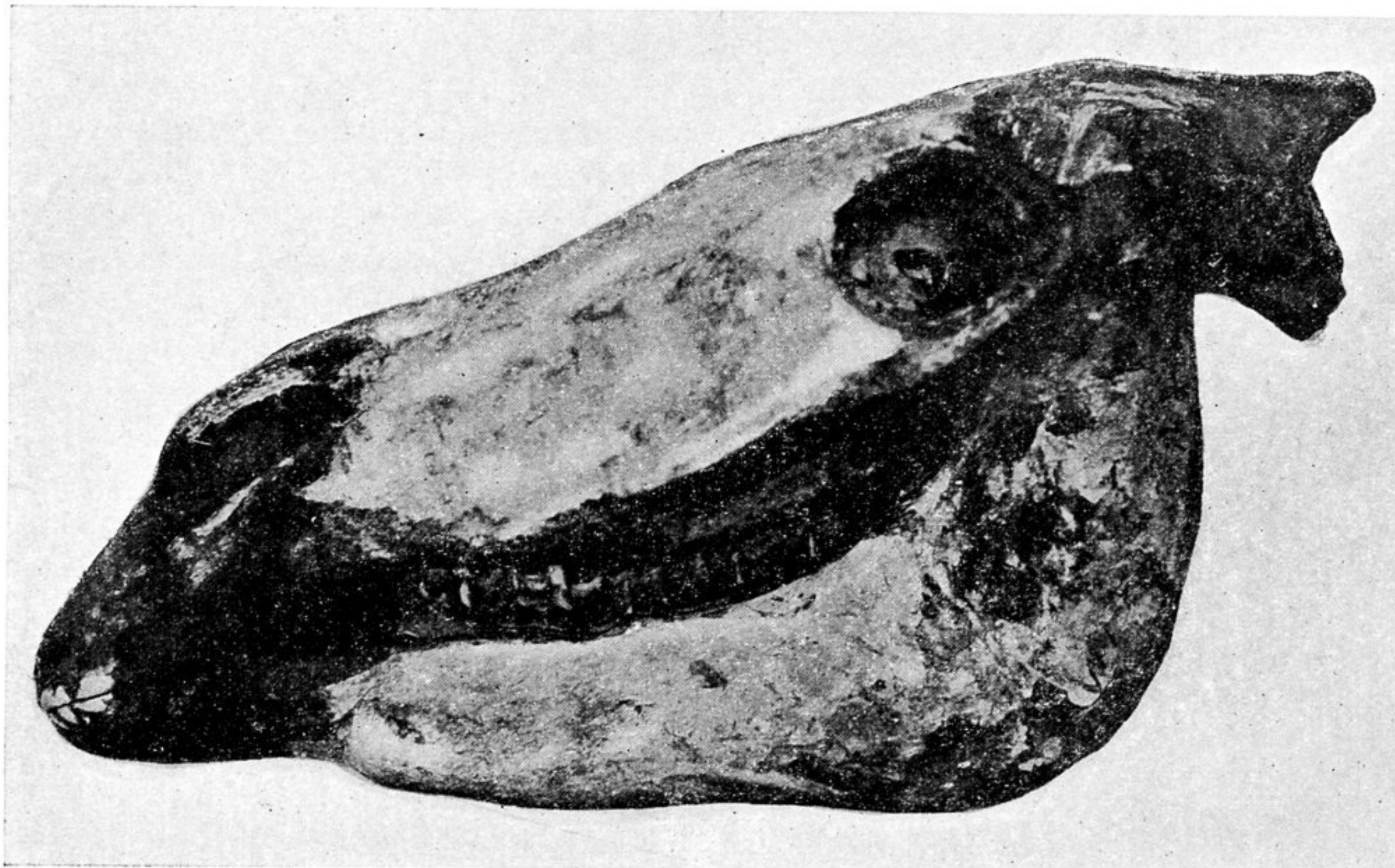

2



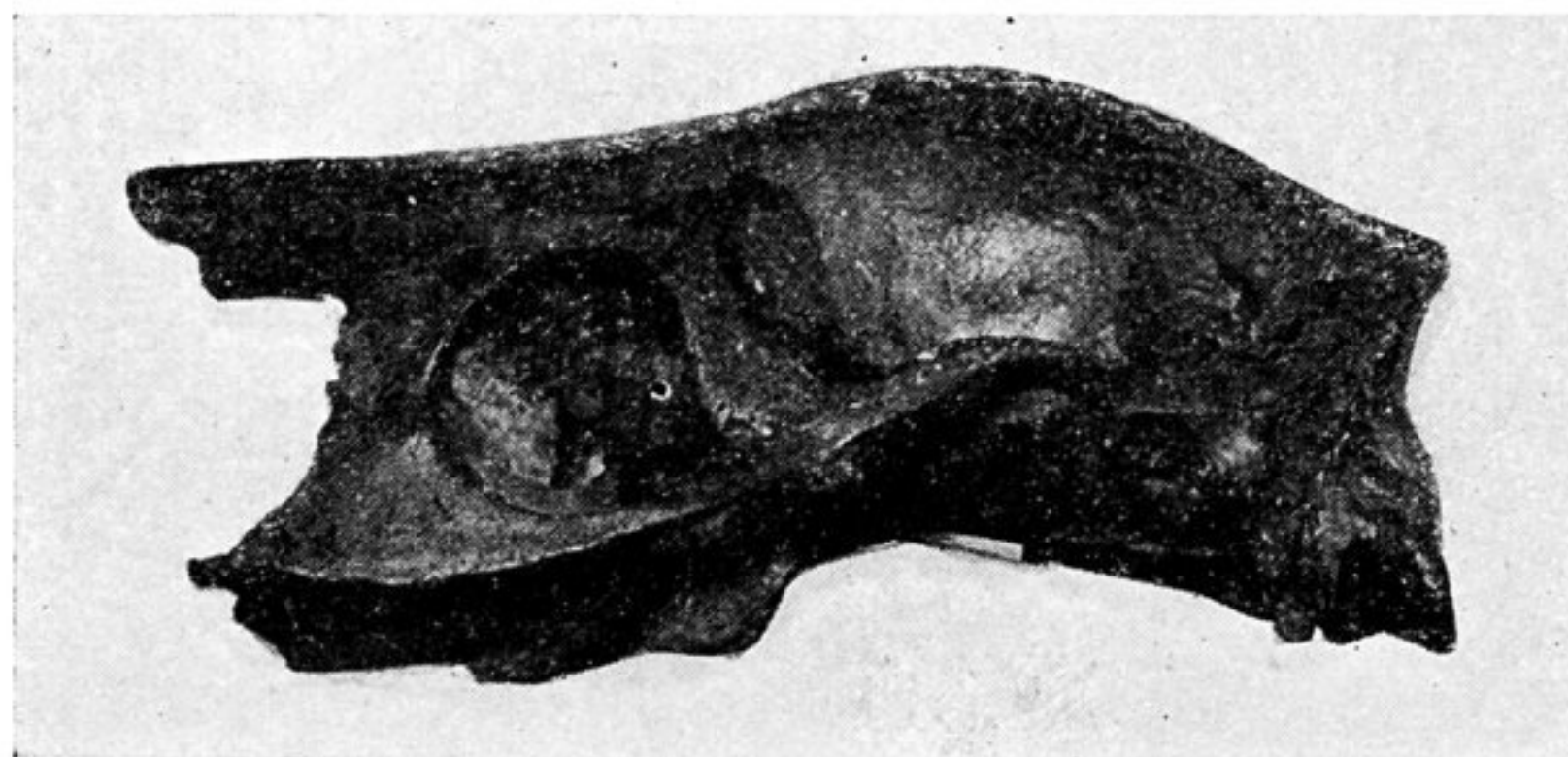

3

FIG. 1. Norma lateralis of skull of horse from Alemannic tomb at Königsfelden (Switzerland).
2. Norma lateralis of skull of *Equus przewalskii* Polyakoff. Photograph by Prof. Noack.
3. Norma lateralis of skull of young Sobrusan horse.